# Bilateral Optic Disc Drusen in Hypermetropic Children of a Family

Ghulam Mustafa Memon, Shakir Zafar, Munira Shakir, Zeeshan Kamil, Syeda Aisha Bokhari

# Pak J Ophthalmol 2012, Vol. 28 No. 3

See end of article for authors affiliations

Correspondence to: Ghulam Mustafa Memon LRBT, Free base Eye Hospital Korangi-2 1/2, Karachi-74900 Optic disc drusen are calcified, round, yellow nodules, with various sizes tend to be located within any part of the optic nerve head. According to most theories they are caused by impaired ganglion cell axonal transport, probably related to a small sclera canal and mechanical obstruction. We report a case of 12 year old male child and his 13 year old sister, both presented with decrease vision in our outpatient department. Fundus examination of both patients revealed bilateral optic disc swellings with no hyperemia. After investigations, it was proved that both patients suffered from bilateral buried optic disc drusen. Decrease vision was because of hypermetropia in both children.

ptic disc drusen, also known as hyaline or colloid bodies, are hyaline, calcified, microbodies situated in the prelaminar part of the optic nerve head<sup>1</sup>. The processes of development of drusen of the optic nerve head is proposed as abnormal axonal metabolism leading to intracellular mitochondrial calcification. Small calcified microbodies are formed and calcium continues to deposit on the surface of these microbodies to form drusen<sup>2</sup>. Axoplasmic transport variation is the anatomic substrate for creation of drusen of the optic disk<sup>3</sup>. Optic disc drusen are associated with shorter and hypermetropic eyes, these anatomical situations and vascular factors may give rise to pathogenesis of drusen<sup>4,5</sup>. Optic disc drusen is present in 3.4 to 24 per 1,000 populations and are bilateral in about 75%6. Optic disc drusen have irregular autosomal dominant inheritance7. Because of continuous calcium deposition, optic disc drusen will increase in size and will become more visible with age. A correct diagnosis of optic disc drusen is compulsory, though effective treatment is not vet present but it is most important to differentiate optic disc drusen from papilledema in order to evade unnecessary neurological examinations<sup>6,8</sup>. Clinical interpretations prove that the optic nerve head drusen are widely asymptomatic and that visual acuity remains unaffected9 but discrete papillary calcifications or hyaline bodies commonly emerge and visual field deficits are commonly noticeable in the second decade of life in patients with pseudopapilledema due to optic

disc drusen<sup>10</sup>. This case is presented to emphasize the importance of optic disc drusen and its association with hypermetropia and inheritance.

## CASE REPORT

12 year old male child and his 13 year old sister presented in our eye outpatient department with decrease vision in both eyes since last 5 year. Both were student and had no systemic illness. General physical examination and systemic examination were unremarkable.

Ophthalmologic examination of male child revealed best corrected visual acuity with correction of +19.5 DS in both eyes to be 6/60 (using Snellen's visual acuity chart) with no pin hole improvement. Best corrected visual acuity of female patient with correction of +19.0DS in both eyes was 6/36 (using Snellen's visual acuity chart) with no pin hole improvement. There was no deviation in any eye and extra ocular muscle movements were full in both eyes of both patients. Both pupils were round, regular and reacting to light and no relative afferent pupillary defect was noted. Biomicroscopic examination of both the anterior segments was unremarkable. Fundoscopic examination showed bilateral blurred and swollen optic discs margins with no hyperemia and with obliteration of the physiological optic disc cupping (Fig 1A, 2A). Venous pulsations were present in both eyes in both patients. Visual field examination by confrontation showed grossly restricted peripheral

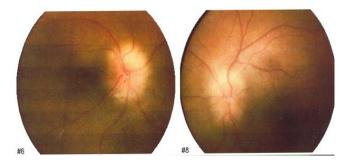



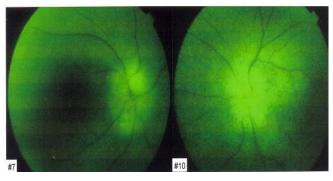

**Fig. 2A:** Fundus photographs of patient showing bilateral optic disc swelling and blurred margins and obliteration of the physiological optic disc cupping.

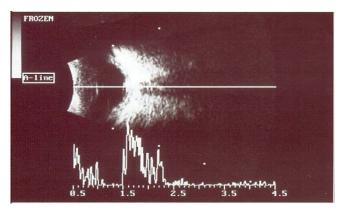

**Fig. B:** B-scan ultrasonograph showing focal high acoustic reflectivity because of calcific deposition.

visual fields in both eyes but it was not possible to perform automatic Humphery perimetry as the patients were young in age so were uncooperative and unable to understand commands for automatic humphery perimetry. A diagnosis of bilateral optic nerve head drusen was made, which was subsequently confirmed by B scan ocular ultrasonography (Fig B) and Optical Coherence Tomography (Fig C) in our ophthalmic outpatient department. Additionally CT scan brain and orbit was done to see the optic nerve head calcification and to exclude any central nervous system pathology. Patients and their parents were informed about the condition and cause of decrease vision, which was hypermetropia and their parents were also informed that they and their other offspring should have an ophthalmic examination to exclude optic disc drusens.

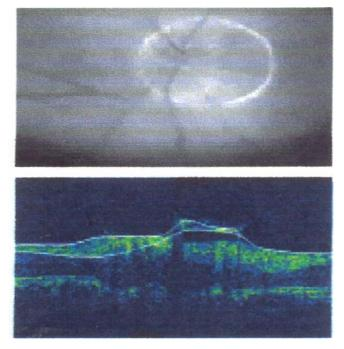

**Fig. C:** Optical Coherence Tomography showing typically elevated optic nerve head and optically empty cavity and perceptible reflection from posterior surface.

# DISSCUSION

Optic disc drusen are congenital and developmental anomalies of the optic nerve head seen frequently in clinical practice, often as an incidental finding during routine ophthalmic examination. Optic disc drusen can affect children as well as adults. It is important to consider optic nerve head drusen in the differential diagnosis of papilledema or optic nerve swelling in any age group<sup>11</sup>. The primary pathology of optic disc drusen is an inherited dysplasia of the optic disc and its blood supply, which influence the formation of optic disc drusen<sup>4,12</sup>. Optic disc drusen has a greater tendency to form in eyes with a small scleral canal; therefore hypermetropic eyes would have a higher rate of optic disc drusen relative to myopic eyes<sup>5</sup>. The diagnosis of optic disc drusen can be made with clinical findings combined with B scan ultrasound, Fundus fluorescein angiography, Ocular computed tomography and newer modalities using optical coherence tomography of optic nerve head,11 but ocular B-Scan ultrasonography, a non-invasive and cost-effective technique is the most sensitive and method of choice in the recognition of optic disc drusen<sup>8,13,15</sup>. Optic disc drusen shows autofluorescence (ability of substance to emit yellow-green light when stimulated by blue light in the absence of fluorescein dye) in Fundus fluorescein angiography. Incidental asymptomatic orbital calcifications are frequently encountered on modern high-resolution CT scan images of the brain and orbit<sup>14</sup>. Optical coherence tomography can differentiate optic disc drusen from papilledema and small optic disc without disc drusen as optic nerve head drusen typically elevate the disc surface and appear as an optically empty cavity, sometimes with a perceptible reflection from the posterior surface. The disc surface is also elevated in cases of papilledema, but has a strong anterior reflection behind which, there is no visible structure. The surface of the small optic nerves was slightly elevated, but with less anterior reflectance,16 therefore OCT of optic nerve head exposed unique and clinically helpful views of optic nerve drusen<sup>17</sup>.

The aim of presenting this case is that we should consider optic disc drusen in any patient who presents with bilateral optic disc swelling, particularly when the patient is hypermetropic and asymptomatic.

### CONCLUSION

In our case the unique feature is presence of bilateral optic disc drusen in hypermetropic two children of the same family. Optic disc drusen may be hereditary and have close association with small scleral canal.

### Author's affiliation

Dr. Ghulam Mustafa Memon Resident Medical Officer LRBT, Free base Eye Hospital Korangi-2 1/2, Karachi-74900

Dr. Shakir Zafar Consultant Ophthalmologist LRBT, Free base Eye Hospital Korangi-2 1/2, Karachi-74900

Dr. Munira Shakir Consultant Ophthalmologist & Head of Pediatric Ophthalmology Department LRBT, Free base Eye Hospital Korangi-2 1/2, Karachi-74900 Dr. Zeeshan Kamil Ophthalmologist LRBT, Free base Eye Hospital Korangi-2 1/2, Karachi-74900 Dr. Syeda Aisha Bokhari Associate Opthalmologist LRBT, Free base Eye Hospital Korangi-2 1/2, Karachi-74900

### REFERENCE

- 1. Wilkins JM, Pomeranz HD. Visual manifestations of visible and buried optic disc drusen. J Neuro-ophthalmol. 2004; 24: 125-9.
- 2. **Tso MO.** Pathology and pathogenesis of drusen of the optic nervehead. Ophthalmology. 1981; 88: 1066-80.
- Spencer WH. Drusen of the optic disk and aberrant axoplasmic transport. The XXXIV Edward Jackson memorial lecture. Am J Ophthalmol. 1978; 85: 1-12.
- 4. **Obuchowska I, Mariak Z.** Refraction and the axial length of the eyeball in patients with the optic disc drusen. Klin Oczna. 2009; 111: 33-6.
- Strassman I, Silverston B, Seelenfreund M. Optic disc drusen and hypermetropia. Metab Pediatr Syst Ophthalmol. 1991; 14: 59-61.
- 6. Auw-Haedrich C, Staubach F, Witschel H. Optic disk drusen. Surv Ophthalmol. 2002; 47: 515-32.
- Lorentzen SE. Drusen of the optic disk, an irregularly dominant hereditary affection. Acta Ophthalmol (Copenh). 1961; 39: 626-43.
- 8. Arbabi EM, Fearnley TE, Carrim ZI. Drusen and the misleading optic disc. Pract Neurol. Feb; 10: 27-30.
- Giarelli L, Ravalico G, Saviano S, et al. Optic nerve head drusen: histopathological considerations clinical features. Metab Pediatr Syst Ophthalmol. 1990; 13: 88-91.
- 10. Hoover DL, Robb RM, Petersen RA. Optic disc drusen in children. J Pediatr Ophthalmol Strabismus. 1988; 25: 191-5.
- 11. Davis PL, Jay WM. Optic nerve head drusen. Semin Ophthalmol. 2003; 18: 222-42.
- 12. Antcliff RJ, Spalton DJ. Are optic disc drusen inherited? Ophthalmology. 1999; 106: 1278-81.
- 13. Kheterpal S, Good PA, Beale DJ, et al. Imaging of optic disc drusen: a comparative study. Eye (Lond). 1995; 9: 67-9.
- 14. **Murray JL, Hayman LA, Tang RA, et al.** Incidental asymptomatic orbital calcifications. J Neuroophthalmol. 1995; 15: 203-8.
- 15. **Kurz-Levin MM, Landau K.** A comparison of imaging techniques for diagnosing drusen of the optic nerve head. Arch Ophthalmol. 1999 ; 117: 1045-9.
- Wester ST, Fantes FE, Lam BL, et al. Characteristics of optic nerve head drusen on optical coherence tomography images. Ophthalmic Surg Lasers Imaging. 41: 83-90.
- 17. **Patel NN, Shulman JP, Chin KJ, et al.** Optical coherence tomography/scanning laser ophthalmoscopy imaging of optic nerve head drusen. Ophthalmic Surg Lasers Imaging. 41: 614-2.